Figure 1: Subcapsular cortical damage (SCCD)

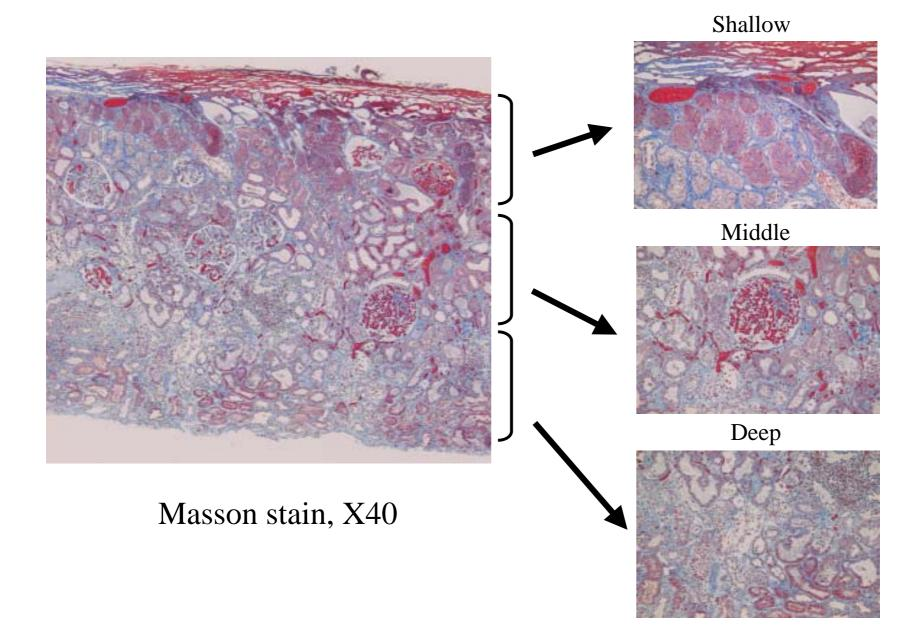

Figure 2: An allograft biopsy specimen with residual pathological changes of SCCD; biopsy performed at 14 days after renal transplantation

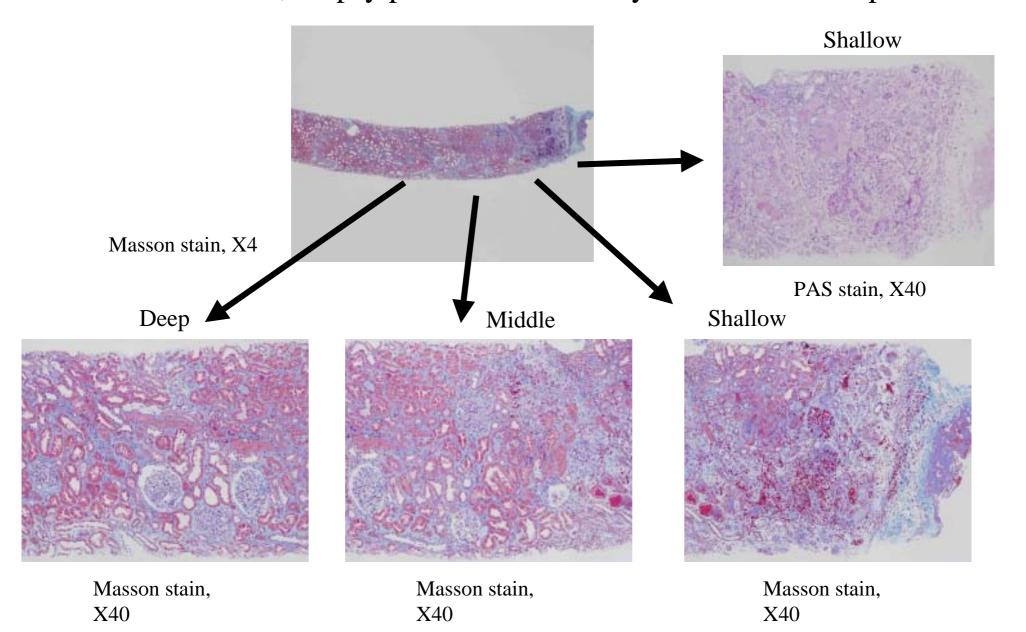

Figure 3: An allograft biopsy specimen with permanent cortical damage due to SCCD; biopsy performed at 441 days after renal transplantation

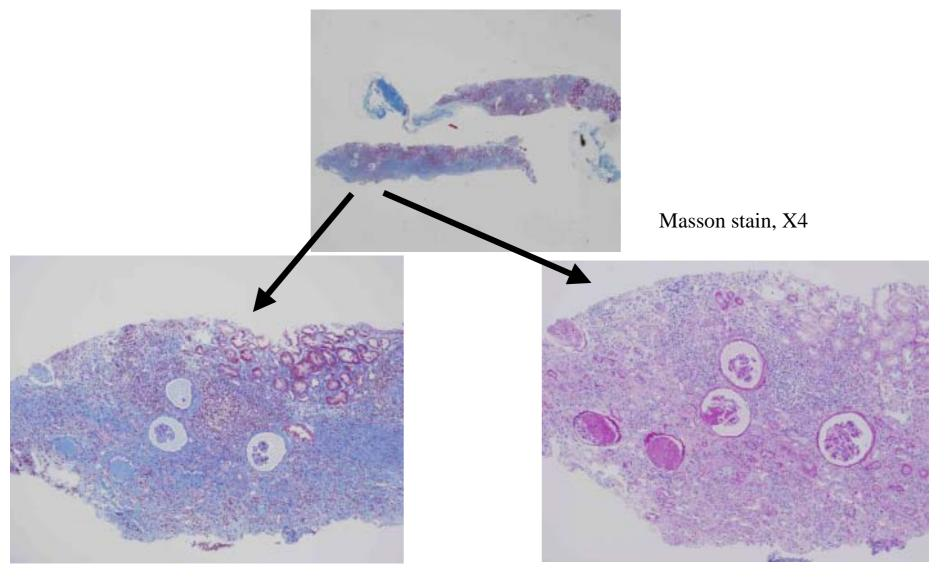

Masson stain, X10

PAS stain, X20